Valvule mitrale vue du ventricule gauche



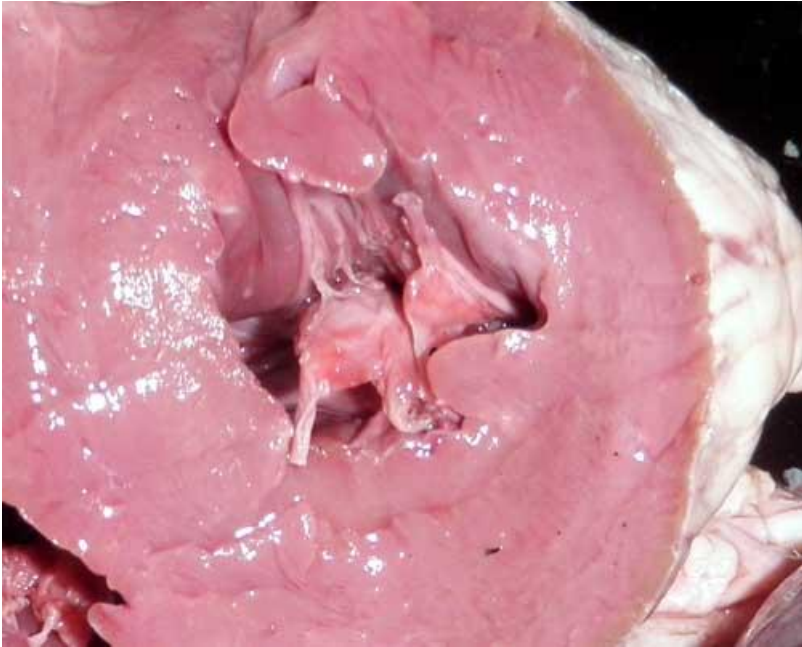

valvule tricuspide vue du ventricule droit



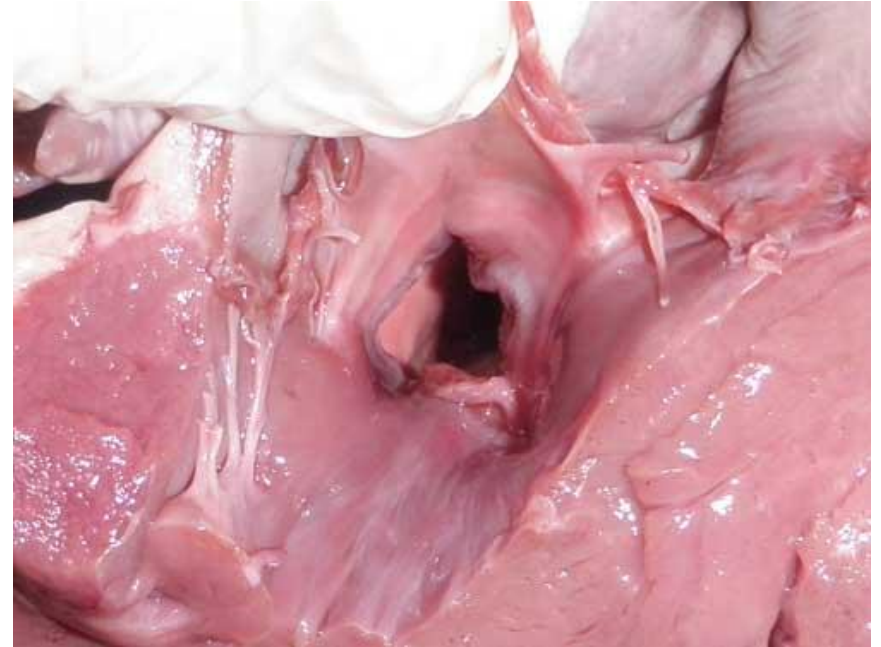

Valvule pulmonaire



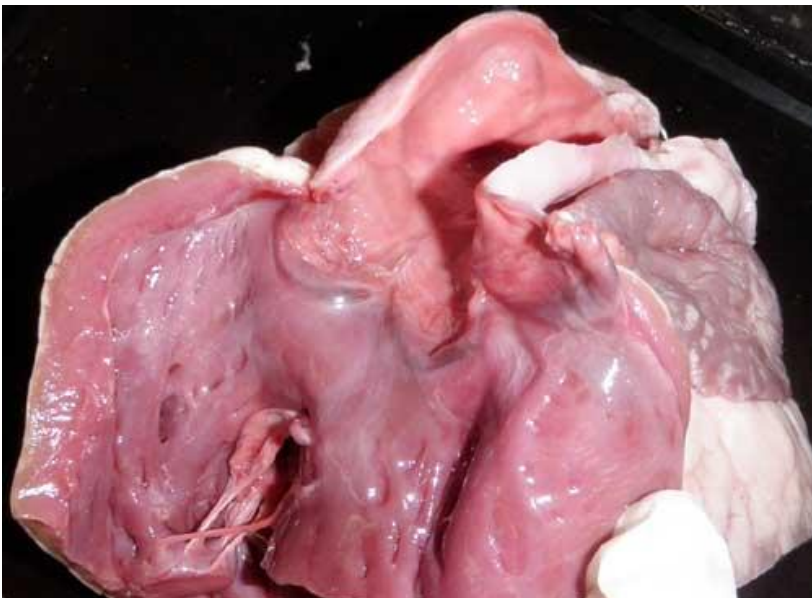

Valvule auriculo-ventriculaire tricuspide (droite)

